

International Blood Research & Reviews

Volume 15, Issue 3, Page 29-38, 2024; Article no.IBRR.121917 ISSN: 2321–7219

# Anesthesia Management in an Eclampsia Patient

# Robert H Sirait <sup>a\*</sup>

<sup>a</sup> Department of Anesthesiology, Faculty of Medicine Universitas Kristen Indonesia & Rumah Sakit Umum Universitas Kristen Indonesia, Jakarta, Indonesia.

Author's contribution

The sole author designed, analysed, inteprted and prepared the manuscript.

Article Information

DOI: https://doi.org/10.9734/ibrr/2024/v15i3342

**Open Peer Review History:** 

This journal follows the Advanced Open Peer Review policy. Identity of the Reviewers, Editor(s) and additional Reviewers, peer review comments, different versions of the manuscript, comments of the editors, etc are available here: https://www.sdiarticle5.com/review-history/121917

Case Report

Received: 11/06/2024 Accepted: 18/08/2024 Published: 21/08/2024

# ABSTRACT

Eclampsia is always considered as a very serious complication of pregnancy which is responsible for numerous maternal and perinatal mortality in global setting. Eclampsia is characterized by seizures in a pregnant or postpartum patient as a result of hypertension. It is an escalation of preeclampsia, which is characterized by high blood pressure associated with pregnancy and is usually accompanied by protein in the urine. This report a case of eclampsia diagnosed in a pregnant woman which underwent anaesthesia management prior to section caesarea. Role of an anesthesiologist in this case is basically to help the obstetrician in charge to prepare the patient for safe operation and prevent any complication. The case is being reported to improve awareness regarding this life threatening entity in women.

**Case Presentation:** A 27 years old (G2P0A1) patient at 36 weeks of gestation, referred to our ER with a history seizure, reduced consciousness with a bitten tongue and gestational hypertension. Her vital signs: NIBP 185/115 mmHg, HR: 90 beats/minute, RR 38x/minute, SpO2 96-97% on NRM 10 lpm. The patient has been infusion with a 5% Dextrose + 6 g MgSO4 (2 g IV + 4 g drip) and a 100 ml Dower Catheter from the regional general hospital. Working diagnosis when admitted to our hospital was 36 weeks of pregnancy G2P0A1 with severe eclampsia and gestational hypertension.

\*Corresponding author: E-mail: robert.sirait@uki.ac.id;

*Cite as:* Sirait, Robert H. 2024. "Anesthesia Management in an Eclampsia Patient". International Blood Research & Reviews 15 (3):29-38. https://doi.org/10.9734/ibrr/2024/v15i3342.

Physical and laboratory examinations showed that the lungs showed smooth wet rhonchi (+/+), then on the extremities there were bilateral leg edema with hemoglobin of 10.8 g/dL, hematocrit 33.9%, platelet count was 85.000/mm3, and proteinuria +2. The clinico-pathologic features were consistent with the diagnosis of eclampsia. The patient was planned for Sectio Caesaria (SC) Cito with general anesthesia. After 7 minutes incision, the baby was born with an APGAR ssore 6/9. The operation procedure took 40 minutes. After surgery the patient transferred to ICU room, connect to ventilator, infusion of MgSO4 was continued, hemodynamic improvement, awareness, extubated, and then discharge from ICU because the anticipated medical complications did not arise and the patient has been deemed fit for step down care.

Keywords: Seizure; gestational hypertension; proteinuria; sectio caesaria; general anesthesia; intensive care unit.

#### 1. INTRODUCTION

Pre-eclampsie and eclampsia are hypertensive complications account for 6-8% of pregnancies [1] and are a significant contributor to maternal and perinatal morbidity and mortality [2]. In the United States, preeclampsia is one of the three main causes of death in pregnant women [3]. Sub-standards handling is often the main cause of increased risk of morbidity and mortality in pregnant women [4]. Preeclampsia characterized hypertension. is bv hypoalbuminemia, and edema which occurs suddenly in pregnancy after 20 weeks [3,4], while eclampsia is the worsening condition of preeclampsia followed by seizures where there was no previous neurological disorder [5].

The emergency of pre-eclampsia in pregnancy occur when definite neurological symptoms appear, e.g., persistent severe headaches, blindness and seizures [5,6]. Those condition usually preceded by worsening hypertension [7] and proteinuria [8] at the end of pregnancy; events that can explain the neurological symptoms of severe pre-eclampsia and Eclampsia precede the occurrence of a reversible posterior encephalopathy syndrome when blood pressure rises [9]. These events occurs in pre-eclampsia which is caused by failure of autoregulation [10].

Theoretically, the main therapy for this condition is to terminate the pregnancy [11]. In the context of anesthesiology, a clear understanding of the pathogenesis of preeclampsi and eclampsia is a must. This currect case report is about the anaesthesia management of an eclampsia patient where the role of an anesthesiologist in this present case is mainly to help the obstetrician in charge to prepare the patient for safe operation and prevent any clinical complication of eclampsia prior, during and after the operation.

# 2. PRESENTATION OF CASE

The following case presented in the form of anaesthetic management for the condition of eclampsia in a pregnant woman who was referred to our hospital from the regional general hospital (RSUD). A 27 years old (G2P0A1) patient at 36 weeks of gestation, body weight (BW) 65 kg, body height (BH) 155 cm, body mass index (BMI): 27.05 kg/m2, Consciousness: Somnolence. The patient was reffered with a history of seizures, decreased consciousness bitten with а tongue, and gestasional hypertension.

Her vital signs as follows: non-invasive blood pressure (NIBP) was 185/115 mmHg, heart rate (HR) was 90 beats/minute, respiratory rate (RR) was 38/minute, peripheral oxygen saturation (SpO2) 96-97%, fever was 37C, and on non rebreather mask (NRM) was 10 lpm. The patient has been given with an intra venous (IV) 5% Dextrose + 6 g MgSO4 (2 g IV + 4 g drip) and a 100 ml Dower Catheter from the Regional General Hospital. Working diagnosis when admitted to our hospital was 36 weeks of pregnancy G2POA1 with severe eclampsia and gestational hypertension.

Physical and laboratory examinations showed that the lungs showed smooth wet rhonchi (+/+), then on the extremities there were bilateral leg edema with hemoglobin of 10.8 g/dL, hematocrit 33.9%, platelet count was 85.000/mm3, and proteinuria +2. The patient was planned for Sectio Caesaria (SC) Cito with general anesthesia. Anesthesiologist meet the patient and her husband, explain carefully the patient's condition and what doctor should do including the possible complication following anesthesia management. After sufficient information given further auestion and no from the patient/husband, informed consent was asked from the husband of the patient. The patient was administered oxygenation 10/lpm (NRM) from emergency room (ER) to the operating room (OT).

The first patient placing in the supine position who has taken in the operating room. Routine monitoring was performed on the patient (NIBP, EKG, SpO2). All equipment is prepered. Asepsis and antisepsis are carried out lege artis, and then the patient wrapped in a sterile manner by the surgeon.

- Before induction the patient was administered preoxygenation, and then followed Propofol 100 mg with atracurium 20 mg and Fentanyl 100 mcg.
- The patient was intubated with a 6.5 cuffed endotracheal tube (ETT). Anesthesia was administered with 50% O2/air and a minimum alveolar concentration (MAC) of 1 with Isoflurane.
- After 7 minutes incision a baby was born with an APGAR score of 6/9 and given 20 interntional units (IU) of oxytocyn. The baby was transferred to the neonatal intensive care unit (NICU). As soon as the baby is born, the anesthesia was manintained with 30 % O2/N2O and 1.5 MAC of Isoflurane. The operation duration: surgery 45 minutes and durina hemodynamics was stable. The patient did not have any bleeding that required transfusion.
- Liquid: input of ringer lactate (RL) solution 800 ml and output: bleeding 300 ml with urine 100 ml
- After the operation was completed, 40 minutes, the patient's blood pressure (NIBP) decreased to 140/90 mmHg and HR: 90 beats/minute. The patient was tansferred to the intensive care unit (ICU) for close monitoring, while still intubated. connect to ventilator usina mode intermittent synchronous mandatory ventilation-pressure support (SIMV-PS) and IV MgSO4 infusion was continued. The patient after approximately 4 hours in ICU room hemodynamic at normal limit, awareness, and contact were good. Soon after that, the mode of ventilator was changed became continous positive airway pressure (CPAP) for during 3 hours, and finally extubated.

Post extubated hemodynamic at normal limit: NIBP 115/76 mmHg; HR: 72 beats/minute; SpO2: 98% and infusion of MgSO4 is continued for 24 hours postoperatively. On the following day, due to the sign of hemodynamic improvement with full awareness of the patient, then the patient was extubated, and then discharge from the ICU because the anticipated medical complications did not arise and the patient has been deemed fit for step down care.

# 3. DISCUSSION

The role of an anesthesiologist in this present case is mainly to help the obstetrician in charge to prepare the patient for safe operation and prevent any clinical complication of eclampsia prior, during and after the operation. Anesthesia management in this case is accomodate the control and prevention of further convulsions, manage and control blood pressure, establish a clear airway for the procedure, prevent major possible complications, to establish sufficient labor analgesia and to maintain good anesthesia for cesarean section.

The Ministry of Health of the Republic of Indonesia (Kemenkes RI) through Infodatin in 2014 [12], divided hypertension in pregnancy (HIP) into 4 (four) types, namely preeclampsiaeclampsia, chronic hypertension, preeclampsia in chronic hypertension which is a combination of preeclampsia with chronic hypertension, and gestational hypertension. [12]

**Hypertension** in Pregnancy, especially preeclampsia, is one of the most important problems in the realm of public health [13] and perinatal medicine [14]. Globally, preeclampsia is the biggest contributor cause of maternal morbidity and mortality [15], which is defined as hypertension that appears after 20 weeks of pregnancy [16] when it is first diagnosed and is accompanied by the presence of protein components in the urine or what is called proteinuria [17]. Eclampsia is the worsening of preeclampsia which is complicated by generalized tonic-clonic seizures [18]. Currently, HIP has been classified as a subtype of toxemia in pregnancy [19] which consists of one or more symptoms in the form of hypertension, proteinuria, and edema during pregnancy. The incidence of HIP, especially preeclampsia and eclampsia, is now at 5-15% [20], and is one of the highest causes of maternal mortality in Indonesia besides infection and bleeding [21].

Preeclampsia is a type of HIP that has a specific diagnosis [22], namely divided into mild and severe preeclampsia. The diagnostic criteria for mild preeclampsi [23] are as follows: hypertension which marked by blood pressure ≥

140/90 mmHg but still less than 160/110, or Increase in systolic blood pressure  $\geq$  30 mmHg or increase in diastolic blood pressure  $\geq$  15 mmHg. That derangement in blood pressure acoompanied with proteinuria 0.3 g/L in 24 hours or qualitatively up to +2.

The diagnosis of severe preeclampsia [24] is made if one or more symptoms are present as follows: (1) Systolic blood pressure ≥ 160 mmHg and diastolic ≥ 110 mmHq. Blood pressure and this does not decrease even though the patient has been treated and is on full bed rest; (2) Proteinuria more than 5 g/L in 24 hours or qualitative +4; (3) Oliguria, a condition marked by the amount of urine production of less than 500 cc in 24 hours and accom panied by an increase in blood creatinine levels; (4) possible subjective complaints in the form of: Visual disturbances: dizziness in the eyes [25]; Cerebral disorders: headache [26]; Epigastric pain in the right upper quadrant of the abdomen and Hyperreflexia [27]; (5) The presence of HELLP syndrome [28], which is consist of several symptoms that include hemolysis, increased liver enzymes, and low platelet count; (6) Cyanosis [29]. In most cases of preeclampsia, proteinuria is almost always present. Proteinuria is defined as the excretion of 300 mg or more protein in 24 hours, or a minimum protein/creatinine ratio of 0.3 mg/dl, which is equivalent of 24-hour protein excretion. A protein reading on a +1 dipstick is also a sign of proteinuria, but because this qualitative method has many false positive and negative results, it is recommended that this measurement only be used if there is no quantitative means of diagnosis.

Pathophysiologically, preeclampsi can be explained as follows:

- **Cardiovascularly:** The endothelium secretes vasoactivity which is dominated by vasoconstrictors [30], such as endothelin [31] and thromboxane A2 [32]. In addition, there is a decrease in renin, angiotensin I and angiotensin II levels [33] compared to normal pregnancy.
- Metablosim shift: (1) Decreased reproduction of prostaglandins [34] released by the placenta; (2) Changes in the balance of prostaglandin production which leads to increased thromboxane [35] which is а strong vasoconstrictor. decreased production of prostacyclin [35] which functions as a vasodilator and decreased production of angiotensin II-III which causes increased sensitivity of blood

vessel muscles to vasopressors; (3) These changes cause vasoconstriction of blood vessels and vasa vasorum [36], resulting in damage, necrosis of blood vessels, and resulting in increased permeability [37] and increased blood pressure [7,13,20,21,30, 32] (4) Damage to blood vessel walls causes and makes it easier for platelets [32] to aggregate and adhesion and ultimately narrows the lumen and further disrupts blood flow to vital organs; (5) Efforts to overcome these platelet deposits result in lysis, which can reduce the blood and coagulation systems

In women with preeclampsia there is always thrombocytopenia [38], decreased levels of several clotting factors, and also reduced erythrocytes count with morphologically have an abnormal shape [39]; a condition which faclitates hemolysis. Injury to the endothelium [30,31,37] can cause increased platelet aggregation, reduce their survival time, and suppress antithrombin III levels which facilitas bleeding easier.

Homeostasis of body fluids showed in preeclampsia [40], sodium retention [41] occurs due to increased secretion of deoxycorticosterone [42] which is the result of progesterone conversion [43]. In pregnant women who experience severe preeclampsia, the extracellular volume will increase and manifest as edema [44] that is more severe than in normal pregnant women.

Cesarean section (SC) is a way of delivering a fetus by making an incision in the uterine wall through the front wall of the abdomen. CS delivery is indicated when normal birth is unsafe, related to problems with the mother's pelvis or the birth canal in the reproductive canal which has the potential to endanger the newborn and the mother [45]. There are two etiologies of SC, namely etiology originating from the mother and etiology originating from the fetus.

Indications for caesarean section are divided into three types, namely absolute, relative and social indications. Complications that can arise during caesarean section are:

a. Puerperal (postpartum) infection [46], which is divided into three, namely mild with a rise in temperature for only a few days, moderate with a higher rise in temperature, accompanied by dehydration and a slightly bloated stomach and severe with peritonitis, sepsis and paralytic ileus.

- b. Bleeding [47], caused by many blood vessels being cut and open, uterine atony and bleeding in the placenta.
- c. Injury to organs near the uterus (bowel, bladder, ureters, blood vessels) [48]. Bladder injuries can be recognized immediately, but ureteral injuries are often discovered too late. Uterine infections are relatively common after CS.
- d. It is possible that spontaneous uterine rupture [49] will occur in the next pregnancy

During the operation, perioperative monitoring [50] is carried out to help the anesthesiologist obtain information on the function of vital organs during perioperation, so they can work safely. Fluid Monitoring helps anesthesiologists [51] conduct more efficient continuous patient observation to maintain patient hemodynamics. Administration of Dextrose 5% + MgSO4 (2 g IV + 4 g drip) to prevent seizures and refractory seizures. Dextrose is used for the management and prevention of hypoglycemia, parenteral nutrition and rehydration [52]. Meanwhile, antenatal use of magnesium sulfate does not show serious side effects such as maternal death, cardiac arrest or respiratory arrest. Magnesium sulfate (MgSO4) [53] is a calcium antagonist that works in the smooth muscle of blood vessels which will cause a decrease in intracellular calcium so that it will relax the arteries, relieve vasospasm, and reduce arterial blood pressure, such as the aorta and smaller resistance vessels including the mesenteric, skeletal muscle, uterus, and cerebral arteries.

After all the anesthesia and resuscitation equipment and anesthesia and resuscitation drugs are ready, the patient is given preoxygenation with 10 lpm NRBAG oxygen [54]. In general, the target of anesthetic management is to maintain the patient's airway to maintain ventilation. Because maternal oxygen reserves decrease in pregnancy, significant arterial desaturation will occur if the patient becomes apneic for even a short time. The mechanical ventilator must be adjusted to maintain PCO2 in the range of 30 to 32 torr.

Administration of analgesics and sedatives [55], namely propofol, atracurium, and fentanyl for the treatment of postoperative pain, must be carried out. If not treated, it can cause agitation, tachycardia, and increased pulmonary complications during the operation. with fastacting analgesia and opioid agents, the aim is to ensure that the patient's hemodynamics remain stable during the operation.

After the patient's surgery, she was treated in the ICU, the patient was controlled with a ventilator. This aims to provide early and intensive multidisciplinary monitoring and diagnosis in an ICU setting to prevent complications and reduce morbidity and mortality. The most common causes for intubation and mechanical ventilation [56] are respiratory failure, hemodynamic instability, and a history of emergency cesarean section.

In postpartum condition, close monitoring of patient is continued regarding vital signs, fluid intake and output, and symptoms for at least 48 h [57]. These type of patients usually receive large amounts of intravenous fluids during labor, delivery, and postpartum. In addition, during the postpartum period there is mobilization of extracellular fluid leading to increased intravascular volume. As a result, women with eclampsia, particularly those with abnormal renal function, those with abruptio placentae, and those with pre-existing chronic hypertension, may subsequently be more likely to develop volume overload and hypertension when the fluid is remobilized to the intravascular space postdelivery and clinically are at increased risk for pulmonary edema and exacerbation of severe and profound hypertension [58]. Hence, it is essential to continue the custody of close observation even in the postpartum period [59]. Regarding intravenous fluids, following delivery, the woman should be fluid restricted in order to wait for the natural diuresis that usually occurs sometime around 36-48 hours post delivery. The total amount of fluid (the total of intravenous and oral fluids) should be restricted to 80 ml/h. Fluid restriction [60] will usually be continued for the duration of magnesium sulfate treatment; however, increased fluid intake may be allowed at an earlier time point in the presence of significant diuresis. Parenteral magnesium sulfate should be continued for at least 24 h after delivery and/or for at least 24 h after the last convulsion. Regarding antihypertensive therapy, methyldopa can be withheld in favor of calcium channel blockers, beta blockers, or alpha blockers [58].

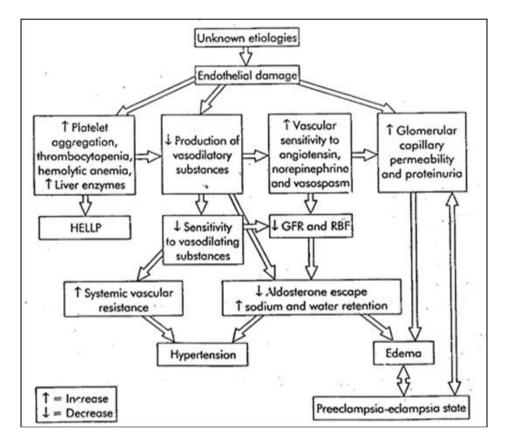

Fig. 1. Pathway of preeclampsi- eclampsia

#### 4. CONCLUSION

A 27 years old (G2P0A1) patient at 36 weeks of gestation. Patient is a referral from the Regional General Hospital (RSUD) to the ER RSU UKI with a history of seizures, loss of consciousness with the tongue bleeding from being bitten, and gestasional hypertension. With vital signs as follows: NRM 185/115 mmHg, HR: 90x/minute, RR 38x/minute, SpO2 96-97% on NRM 10 lpm. The patient has been given an infusion of Dextrose 5% + MgSO4 (2 g IV + 4 g drip) and D.C 100 ml from regional general hospital (RSUD). The patient was undergoing Sectio Caesaria (SC) Cito with general anesthesia. The baby was born with APGAR score 6/9. Duration of surgery of 40 minutes. After baby was born and the operation was completed the patient's NIBP 140/90 mmHg, HR: 90x/minute. The patient was treated in the ICU, connect to ventilator with mode SIMV-PS, infusion of MgSO4 was continued. hemodynamic improvement, awerness, mode ventilator synchronizes to CPAP, and then extubated. Post extubation Vital Signs, namely NIBP 115/76 mmHg; HR: 72x/minute; SpO2: 98%, infusion of MgSO4 continues. Administration of infusion

Dextrose 5% + MgSO4 (2 g IV + 4 g drip) to prevent seizures and the possibility of refractory seizures. Dextrose is used for the management and prevention of hypoglycemia, parenteral nutrition and rehydration. In the patient of the following case. various actions and administration of medication were carried out appropriately and immediately to prevent further complications from the eclampsia condition she experiencing. Severe preeclampsia, was eclampsia and HELLP syndrome are serious and life-threatening conditions faced by pregnant women. Immediate treatment in the following cases will provide a better prognosis.

#### DISCLAIMER (ARTIFICIAL INTELLIGENCE)

Author(s) hereby declare that NO generative Al technologies such as Large Language Models (ChatGPT, COPILOT, etc) and text-to-image generators have been used during writing or editing of manuscripts.

#### CONSENT

As per international standards or university standards, patient(s) written consent has been

collected and preserved by the author(s).

# ETHICAL APPROVAL

As per international standards or university standards written ethical approval has been collected and preserved by the author(s).

# **COMPETING INTERESTS**

Author has declared that no competing interests exist.

# REFERENCES

- 1. Report of the National High Blood Pressure Education Program Working Group on High Blood Pressure in Pregnancy. Am J Obstet Gynecol. 2000;183(1):S1–S22.
- Ford ND, Cox S, Ko JY, et al. Hypertensive Disorders in Pregnancy and Mortality at Delivery Hospitalization — United States, 2017–2019. MMWR Morb Mortal Wkly Rep. 2022;71:585–591. Available:http://dx.doi.org/10.15585/mmwr. mm7117a1
- Karrar SA, Martingano DJ, Hong PL. Preeclampsia. In: Stat Pearls. Treasure Island (FL): StatPearls Publishing; 2024. Available:https://www.ncbi.nlm.nih.gov/boo ks/NBK570611/
- 4. US Preventive Services Task Force. Preeclampsia: Screening for US Task Preventive Services Force Recommendation Statement. JAMA. 2017;317(16):1661-7. Available:https://doi.org/10.1001/jama.201 7.3439
- Makrigiannakis A, Petsas G, Chrousos GP. Eclampsia and Pre-Eclampsia. Ed(s): Fink G. Encyclopedia of Stress (Second Edition), Academic Press. 2007;880-4. ISBN 9780123739476, Available:https://doi.org/10.1016/B978-012373947-6.00480-3.
- Miller EC, Vollbracht S. Neurology of Preeclampsia and Related Disorders: An Update in Neuro-obstetrics. Curr Pain Headache Rep. 2021;25(6):40. Available:https://doi.org/10.1007/s11916-021-00958-z.
- Wiles K, Damodaram M, Frise C. Severe hypertension in pregnancy. Clinical Medicine. 2021;21(5):e451-e456. Available:https://doi.org/10.7861/clinmed.2 021-0508.

- Fishel Bartal M, Lindheimer MD, Sibai BM. Proteinuria during pregnancy: Definition, pathophysiology, methodology, and clinical significance. Am J Obstet Gynecol. 2022;226(2S):S819-S834. Available:https://doi.org/10.1016/j.ajog.202 0.08.108.
- Shaikh N, Nawaz S, Ummunisa F, Shahzad A, Hussain J, Ahmad K, Almohannadi HS, Sharara HA. Eclampsia and posterior reversible encephalopathy syndrome (PRES): A retrospective review of risk factors and outcomes. Qatar Med J. 2021;2021(1):4. Available:https://doi.org/10.5339/qmj.2021. 4.
- Van Veen TR, Panerai RB, Haeri S, Singh J, Adusumalli JA, Zeeman GG, Belfort MA. Cerebral autoregulation in different hypertensive disorders of pregnancy. Am J Obstet Gynecol. 2015;212(4):513.e1-7. Available:https://doi.org/10.1016/j.ajog.201 4.11.003.
- Mark K, Flanagan N, Hurvitz J, Chawla K. Abortion in women with severe preeclampsia and eclampsia prior to 24 weeks gestation. Contraception. 2021;103(6):420-422. Available:https://doi.org/10.1016/j.contrace ption.2021.01.012.
- 12. Kementerian Kesehatan RI: Info Datin Ibu. Diakses pada 23 Juli 2018. 2014;1-3. Available:http://www.depkes.go.id/folder/vi ew/01/structure-publikasi-pusdatininfodatin.html
- Luger RK, Kight BP. Hypertension In Pregnancy. In: Stat Pearls. Treasure Island (FL): StatPearls Publishing; 2024. Available:https://www.ncbi.nlm.nih.gov/boo ks/NBK430839/
- Belay Tolu L, Yigezu E, Urgie T, Feyissa GT. Maternal and perinatal outcome of preeclampsia without severe feature among pregnant women managed at a tertiary referral hospital in urban Ethiopia. Plos One. 2020;15(4):e0230638. Available:https://doi.org/10.1371/journal.
- Souza JP, Day LT, Rezende-Gomes AC, Zhang J, Mori R, Baguiya A, et al. A global analysis of the determinants of maternal health and transitions in maternal mortality. Lancet Glob Health. 2024;12(2):e306e316.

Available:https://doi.org/10.1016/S2214-109X(23)00468-0.

16. Dahlia R, Peterson E. A critical review of early-onset and late-onset preeclampsia.

Obstetrical and Gynecological Survey. 2011;66(8):497-506. Available:https://doi.org/10.1097/OGX.0b0 13e3182331028

- Müller-Deile J, Schiffer M. Preeclampsia from a renal point of view: Insides into disease models, biomarkers and therapy. World J Nephrol. 2014;3(4):169-81. Available:https://doi.org/10.5527/wjn.v3.i4. 169
- Cipolla MJ, Kraig RP. Seizures in women with preeclampsia: Mechanisms and management. Fetal Matern Med Rev. 2011;22(2):91-108. Available:https://doi.org/10.1017/S0965539 511000040.
- Purkerson ML, Vekerdy L. A History of Eclampsia, Toxemia and the Kidney in Pregnancy. Am J Nephrol. 1999;19(2): 313–319. Available:https://doi.org/10.1159/00001346

20. Bello NA, Zhou H, Cheetham TC, Miller E, Getahun DT, Fassett MJ, Reynolds K. Prevalence of Hypertension Among Pregnant Women When Using the 2017 American College of Cardiology/American Heart Association Blood Pressure Guidelines and Association With Maternal and Fetal Outcomes. JAMA Netw Open. 2021;4(3):e213808.

DOI:10.1001/jamanetworkopen.2021.3808. Erratum in: JAMA Netw Open. 2021; 4(4):e2112000.

Available:https://doi.org/10.1001/jamanetw orkopen.2021.12000.

- Akbar MIA, Bachnas MA, Mose JC, Dachlan EG, Ernawati, Dekker GA, et al. Cahpter 28. The massive problem of preeclampsia in Indonesia: In need of a redesigned national health care system. Pregnancy Hypertension. 2018;13(1):S16. Available:https://doi.org/10.1016/j.preghy.2 018.08.051.
- 22. Duhig K, Vandermolen B, Shennan A. Recent advances in the diagnosis and management of pre-eclampsia. F1000Res. 2018;7:242. Available:https://doi.org/10.12688/f1000res earch.12249.1
- Kaaja RJ, Moore MP, Yandle TG, Ylikorkala O, Frampton CM, Nicholls MG. Blood pressure and vasoactive hormones in mild preeclampsia and normal pregnancy. Hypertens Pregnancy. 1999; 18(2):173-87.

Available:https://doi.org/10.3109/10641959 909023077.

- 24. Aracil Moreno I, Rodríguez-Benitez P, Ruiz-Minaya M, Bernal Claverol M, Ortega Abad V, Hernández Martin C, et al. Maternal Perinatal Characteristics in Patients with Severe Preeclampsia: A Case-Control Nested Cohort Study. Int J Environ Res Public Health. 2021; 18(22):11783. Available:https://doi.org/10.3390/ijerph182 211783.
- 25. Wiedemann J, Altay L, Neugebauer A, Krohne T, Cursiefen C. Visual complaints in pregnancy: (pre)eclampsia as a chameleon. GMS Ophthalmol Cases. 2022;12:Doc21. Available:https://doi.org/10.3205/oc000208
- Miller EC, Vollbracht S. Neurology of Preeclampsia and Related Disorders: an Update in Neuro-obstetrics. Curr Pain Headache Rep. 2021;25(6):40. Available:https://doi.org/10.1007/s11916-021-00958-z.
- 27. Narkhede AM, Karnad DR. Preeclampsia and Related Problems. Indian J Crit Care Med. 2021;25(Suppl 3):S261-S266. Available:https://doi.org/10.5005/jpjournals-10071-24032.
- Khalid F, Mahendraker N, Tonismae T. HELLP Syndrome. In: Stat Pearls. Treasure Island (FL): StatPearls Publishing; 2024. Available:https://www.ncbi.nlm.nih.gov/boo ks/NBK560615/
- 29. Chaiworapongsa T, Chaemsaithong P, Yeo L, Romero R. Pre-eclampsia part 1: Current understanding of its pathophysiology. Nat Rev Nephrol. 2014; 10(8):466-80. Available:https://doi.org/10.1038/nrneph.20 14.102.
- Lamarca B. Endothelial dysfunction. An important mediator in the pathophysiology of hypertension during pre-eclampsia. Minerva Ginecol. 2012;64(4):309-20.
- Saleh L, Verdonk K, Visser W, Van den Meiracker AH, Danser AH. The emerging role of endothelin-1 in the pathogenesis of pre-eclampsia. Ther Adv Cardiovasc Dis. 2016;10(5):282-93. Available:https://doi.org/10.1177/17539447 15624853.
- 32. Liel N, Nathan I, Yermiyahu T, Zolotov Z, Lieberman JR, Dvilansky A, Halushka PV. Increased tlet thromboxane

A2/prostaglandin H2 receptors in patients with pregnancy induced hypertension. Thromb Res. 1993;70(3):205-10. Available:https://doi.org/10.1016/0049-3848(93)90126-9.

- Irani RA, Xia Y. Renin angiotensin signaling in normal pregnancy and preeclampsia. Semin Nephrol. 2011;31 (1):47-58. Available:https://doi.org/10.1016/j.semnep hrol.2010.10.005.
- Kellie FJ. Prostaglandin A for treating pre-eclampsia. Cochrane Database Syst Rev. 2017;2017(6):CD009657. Available:https://doi.org/10.1002/14651858 .CD009657.
- 35. Wang Y, Zhang Y, Canzoneri BJ, Gu Y, Philibert L, Lewis DF. Prostacyclin and thromboxane levels in women with severe preeclampsia undergoing magnesium sulfate therapy during antepartum and postpartum periods. Hypertens Pregnancy. 2008;27(1):17-27. Available:https://doi.org/10.1080/10641950

Available:https://doi.org/10.1080/10641950 701825721.

36. Martínez-Martínez MM, Fernández-Travieso J, Gómez Muñoz N, Varela Mezquita B, Almarcha-Menargues ML, Miralles Martínez Cerebral A. hemodynamics and vasoconstriction in preeclampsia: From diagnosis to resolution. Pregnancy Hypertens. 2021;26: 42-47.

Available:https://doi.org/10.1016/j.preghy.2 021.08.114.

- Bergman L, Acurio J, Leon J, Gatu E, Friis T, et al. Preeclampsia and increased permeability over the blood–brain barrier: A role of vascular endothelial growth Receptor 2, American Journal of Hypertension. 2021;34(1):73–81. Available:https://doi.org/10.1093/ajh/hpaa1 42
- Mangla A, Hamad H. Thrombocytopenia in Pregnancy. In: Stat Pearls. Treasure Island (FL): Stat Pearls Publishing; 2024. Available:https://www.ncbi.nlm.nih.gov/boo ks/NBK547705/
- Giosheva I, Strijkova V, Komsa-Penkova R, Krumova S, Langari A, Danailova A, et al. Membrane Lesions and Reduced Life Span of Red Blood Cells in Preeclampsia as Evidenced by Atomic Force Microscopy. Int J Mol Sci. 2023 Apr 12;24(8):7100. https://doi.org/10.3390/ijms24087100.
- 40. Gyselaers W, Vonck S, Staelens AS, Lanssens D, Tomsin K, Oben J, Dreesen

P, Bruckers L. Body fluid volume homeostasis is abnormal in pregnancies complicated with hypertension and/or poor fetal growth. Plos One. 2018;13(11) :e0206257.

Available:https://doi.org/10.1371/journal.po ne.0206257

CC, Μ, Chov SW. 41. Hu Katerelos Crossthwaite A, Walker SP, Pell G, et al. Pre-eclampsia is associated with altered of the expression renal sodium transporters NKCC2, NCC and ENaC in urinary extracellular vesicles. Plos One. 2018;13(9):e0204514. Available:https://doi.org/10.1371/journal.po

ne.0204514.

- Marques P, Tufton N, Bhattacharya S, Caulfield M, Akker SA. Hypertension due to a deoxycorticosterone-secreting adrenal tumour diagnosed during pregnancy. Endocrinol Diabetes Metab Case Rep.. 2019;2019:18-0164. Available:https://doi.org/10.1530/EDM-18-0164.
- 43. Meher S, Duley L. Progesterone for preventing pre-eclampsia and its complications. Cochrane Database Syst Rev. 2006;2006(4):CD006175. Available:https://doi.org/10.1002/14651858 .CD006175.
- 44. MacGillivray I, Campbell DM. The relevance of hypertension and oedema in pregnancy. Clin Exp Hypertens. 1978;1980;2(5):897-914. Available:https://doi.org/10.3109/10641968 009037148.
- 45. Sung S, Mahdy H. Cesarean Section. In: Stat Pearls. Treasure Island (FL): Stat Pearls Publishing; 2024. Available:https://www.ncbi.nlm.nih.gov/boo ks/NBK546707/
- 46. Feruza N, Wang Z. Evaluation of puerperal and postpartum infections after cesarean section and their clinical outcomes. Open Journal of Internal Medicine. 2023;13:330-350.

Available:https://doi.org/10.4236/ojim.2023 .134030

47. Fawcus S, Moodley J. Postpartum haemorrhage associated with caesarean section and caesarean hysterectomy. Best Pract Res Clin Obstet Gynaecol. 2013; 27(2):233-49. Available:https://doi.org/10.1016/j.bpobgyn

.2012.08.018. 48. Ahmed F, Al-Wageeh S, Badheeb M, Altam A, Alsharif A. latrogenic ureteral and colonic injuries during emergency cesarean section: A lesson learned from a surgical catastrophe – a case report. Int Med Case Rep J. 2023;16:251-256.

Available:https://doi.org/10.2147/IMCRJ.S4 07241

- 49. Togioka BM, Tonismae T. Uterine Rupture. In: Stat Pearls. Treasure Island (FL): StatPearls Publishing; 2024. Available:https://www.ncbi.nlm.nih.gov/boo ks/NBK559209/
- Zeleke ME, Chekol WB, Kasahun HG, Mekonnen ZA, Filatie TD, Melesse DY, et al. Perioperative management of surgical procedure during pregnancy: A systematic review. Ann Med Surg (Lond). 2024; 86(6):3432-3441. Available:https://doi.org/10.1097/MS9.0000 00000002057.
- 51. Mercier FJ. Cesarean delivery fluid management. Curr Opin Anaesthesiol. 2012;25(3):286-91. Available:https://doi.org/10.1097/ACO.0b0 13e3283530dab.
- 52. Rijs K, Mercier FJ, Lucas DN, Rossaint R, Klimek M, Heesen M. Fluid loading therapy to prevent spinal hypotension in women undergoing elective caesarean section: Network meta-analysis, trial sequential analysis and meta-regression. Eur J Anaesthesiol. 2020;37(12):1126-1142.

Available:https://doi.org/10.1097/EJA.0000 00000001371.

53. Ma S, Zhang Y, Li Q. Magnesium sulfate reduces postoperative pain in women with cesarean section: A meta-analysis of randomized controlled trials. Pain Pract.. 2022;22(1):8-18.

DOI: https://doi.org/10.1111/papr.13022.

54. Weekley MS, Bland LE. Oxygen Administration. In: Stat Pearls. Treasure Island (FL): StatPearls Publishing; 2024. Available:https://www.ncbi.nlm.nih.gov/boo ks/NBK551617/

- 55. Liu H, Wang Y, Li F, Ren W, Yuan L. Analgesic and sedative effects of different doses of dexmedetomidine combined with Butorphanol in continuous analgesia after a cesarean section. Front Surg. 2022; 9:896536. Available:https://doi.org/10.3389/fsurg.202
- 2.896536.
  56. Alvarado AC, Panakos P. Endotracheal Tube Intubation Techniques. In: Stat Pearls. Treasure Island (FL): Stat Pearls Publishing; 2024. Available:https://www.ncbi.nlm.nih.gov/boo ks/NBK560730/
- 57. Parthasarathy S, Kumar VR, Sripriya R, Ravishankar M. Anesthetic management of a patient presenting with eclampsia. Anesth Essays Res. 2013;7(3):307-12. Available:https://doi.org/10.4103/0259-1162.123214.
- 58. Hauspurg A, Jeyabalan A. Postpartum preeclampsia or eclampsia: Defining its place and management among the hypertensive disorders of pregnancy. Am J Obstet Gynecol. 2022;226(2S):S1211-S1221. Available:https://doi.org/10.1016/j.ajog.202

Available:https://doi.org/10.1016/j.ajog.202 0.10.027.

- 59. Bisson C, Dautel S, Patel E, Suresh S, Dauer P, Rana S. Preeclampsia pathophysiology and adverse outcomes during pregnancy and postpartum. Front Med (Lausanne). 2023;10:1144170. Available:https://doi.org/10.3389/fmed.202 3.1144170.
- 60. Silva WAD, Varela CVA, Pinheiro AM, Scherer PC, Francisco RPV, Torres MLA, Carmona MJC, Bliacheriene F, Andrade LC. Pelosi Ρ. Malbouisson LMS. Restrictive versus liberal fluid therapy for post-cesarean acute kidney injury in severe preeclampsia: A pilot randomized clinical trial. Clinics (Sao Paulo). 2020;75:e1797. Available:https://doi.org/10.6061/clinics/20 20/e1797

**Disclaimer/Publisher's Note:** The statements, opinions and data contained in all publications are solely those of the individual author(s) and contributor(s) and not of the publisher and/or the editor(s). This publisher and/or the editor(s) disclaim responsibility for any injury to people or property resulting from any ideas, methods, instructions or products referred to in the content.

© Copyright (2024): Author(s). The licensee is the journal publisher. This is an Open Access article distributed under the terms of the Creative Commons Attribution License (http://creativecommons.org/licenses/by/4.0), which permits unrestricted use, distribution, and reproduction in any medium, provided the original work is properly cited.

Peer-review history: The peer review history for this paper can be accessed here: https://www.sdiarticle5.com/review-history/121917