

Journal of Advances in Medicine and Medical Research

Volume 36, Issue 11, Page 353-366, 2024; Article no.JAMMR.126540 ISSN: 2456-8899, NLM ID: 101711724 (Past name: British Journal of Medicine and Medical Research, Past ISSN: 2231-0614, NLM ID: 101570965)

# Exploring Photobiomodulation Therapy for Long COVID Xerostomia: A Randomized Controlled Pilot Trial

Susyane Vieira Oliveira <sup>a++</sup>, Ana Cristina Ferreira Garcia Amorim <sup>a,b++#</sup>, Talita Oliveira Lima <sup>a†</sup>, Gabriela Laís da Silva <sup>c‡</sup>, Juliana Regina de Oliveira <sup>c‡</sup>, Maria Fernanda Setúbal Destro Rodrigues <sup>a^</sup> and Rebeca Boltes Cecatto <sup>a,d++##\*</sup>

 <sup>a</sup> Biophotonics-medicine Post-graduate Program, Universidade Nove de Julho/UNINOVE, 249 Vergueiro Street, Liberdade, São Paulo, SP, 01504-001, Brazil.
 <sup>b</sup> Department of Medicine Universidade Federal de Goiás, Primeira Avenida Leste Universitário Sector, 74.605-020, Goiânia, Goiás, Brazil.
 <sup>c</sup> School of Medicine of Universidade Nove de Julho UNINOVE, 21, Harry Simonsen, Vila das Palmeiras, Guarulhos - SP, 07013-110, Brazil.
 <sup>d</sup> Rehabilitation Service of the Rede Lucy Montoro Faculdade de Medicina Universidade de Sao Paulo, Sao Paulo, 01246-903, Brazil.

#### Authors' contributions

This work was carried out in collaboration among all authors. Author SVO did the conceptualization, writing - original draft, methodology, project administration, validation, data collection, data analysis, writing - review & editing. Authors ACFGA and TOL did the visualization, resources, writing - original draft, writing - review & editing. Authors GLS and JRO did the visualization, resources, data collection, writing - original draft, writing - review & editing. Author MFDS did the resources, writing – draft and review & editing. Author RBC did the conceptualization, project administration, methodology, supervision, data curation, resources, writing – original draft, review & editing. All authors read and approved the final manuscript.

#### Article Information

DOI: https://doi.org/10.9734/jammr/2024/v36i115647

- ^ Ph.D. Professor;
- ## M.D. Ph.D. Professor;

*Cite as:* Oliveira, Susyane Vieira, Ana Cristina Ferreira Garcia Amorim, Talita Oliveira Lima, Silva Gabriela Laís da, Juliana Regina de Oliveira, Maria Fernanda Setúbal Destro Rodrigues, and Rebeca Boltes Cecatto. 2024. "Exploring Photobiomodulation Therapy for Long COVID Xerostomia: A Randomized Controlled Pilot Trial". Journal of Advances in Medicine and Medical Research 36 (11):353-66. https://doi.org/10.9734/jammr/2024/v36i115647.

<sup>++</sup> M.D.;

<sup>#</sup> Physiatry Professor of Orthopaedy, Traumathology, Plastic Surgery and Physiatry;

<sup>†</sup> Nurse;

<sup>&</sup>lt;sup>‡</sup> Medical Student;

 $<sup>\</sup>label{eq:corresponding} \ensuremath{\texttt{``Corresponding author: E-mail: rebeca.boltes} @gmail.com, rebeca.boltes} @uni9.pro.br;$ 

Oliveira et al.; J. Adv. Med. Med. Res., vol. 36, no. 11, pp. 353-366, 2024; Article no.JAMMR.126540

Open Peer Review History: This journal follows the Advanced Open Peer Review policy. Identity of the Reviewers, Editor(s) and additional Reviewers, peer review comments, different versions of the manuscript, comments of the editors, etc are available here: https://www.sdiarticle5.com/review-history/126540

Original Research Article

Received: 11/09/2024 Accepted: 13/11/2024 Published: 19/11/2024

#### ABSTRACT

**Aims:** To investigate the effects of a photobiomodulation protocol in the treatment of long COVID-19 xerostomia

**Study Design:** This is a single-center, randomized, controlled, double-blind pilot clinical trial.

**Methodology:** 10 patients with long COVID-19 xerostomia are randomized into two groups. The participants receive a standard xerostomia treatment and also a low-intensity photobiomodulation therapy or placebo photobiomodulation therapy on the cutaneous topography of the salivary glands (a RED LED cluster, 2 J/cm<sup>2</sup>, 108 J per session, twice a week for six weeks). The outcomes measured using the Oral Health Impact Profile (OHIP-14), Xerostomia Inventory (XI) Scale, Brazilian version of SF-36 Quality of Life Scale, Brazilian Version of Functional Independence Measure (FIM), sialometry and salivary pH before and after the therapeutic period of six weeks of intervention.

**Results:** there were no significant differences between the photobiomodulation and placebo groups in the baseline or post-intervention moments for evaluated outcomes. In the individual analysis of the OHIP-14 and XI items, a difference was observed in the values of the PBM group comparing the pre-intervention baseline moment with the post-intervention PBM moment, not founded in the placebo group. No adverse effects are reported.

**Conclusion:** This PBM protocol was not superior to placebo in treating long COVID xerostomia for the evaluated outcomes. This study has limitations such as the small sample size and unblinding issues, which may have leading to a lack of significant results for primary outcomes in both the PBM and placebo groups. PBM irradiation of the salivary glands could be studied as a future approach to improving salivary production in patients with xerostomia due to long COVID.

Keywords: Xerostomia; photobiomodulation, low level laser therapy; long COVID.

#### 1. INTRODUCTION

Xerostomia is defined as a subjective sensation of dry mouth described by patients. It is often associated with hyposalivation (reduced salivary Several flow rate) [1]. common oral consequences of dry mouth are reported, including altered taste, difficulty in eating, chewing, and swallowing, halitosis, chronic burning sensation, and intolerance to spicy foods. These changes can lead to altered food and fluid choices, potentially compromising nutritional status. Xerostomia also increases the risks of choking and aspiration pneumonia [2].

The sensation of dry mouth is a complex condition, reflecting a physiological deficiency with or without perceived dysfunction in the volume and molecular composition of saliva [3]. Oral dryness can be caused by many factors,

accompanied by complaints across a wide clinical spectrum, with distinct pathophysiologies depending on the etiology. The reported prevalence of xerostomia in the literature from various etiologies ranges from 10% to 80% [4]. A condition currently under study is long COVID-19 xerostomia.

Different descriptions of long COVID have already been proposed. The term "long COVID-19" is commonly used to describe a broad range of signs and symptoms that persist or develop after acute COVID-19, lasting at least two months after the initial infection and not attributable to other underlying diseases [5]. The mechanisms involved in the development of long COVID are still not fullv understood, and current explanations should be considered as theories rather than established evidence.

Hypothesis are based on a combination of pathophysiological mechanisms mediated by a set of individual risk factors such as biological sex. severity of acute illness, symptoms during the acute phase, residual tissue damage from infection, increased presence of tissue angiotensin-converting enzyme 2 (ACE2). continuous immune stimulation from reservoirs of persistent infection, chronic disruption of immune subsets after contamination, altered Aquaporin Activity and the activation of an heightened autoimmune response following acute infection [6,7].

High heterogeneity has been found among studies concerning clinical symptoms manifestations of long COVID. Regarding the mouth, oral cavity, and nasopharynx, the most common manifestation was altered taste. followed by xerostomia and oral ulceration, with grouped prevalence rates of 48%, 35%, and 21%, respectively. Given the possibility of persistent oral dysfunctions after COVID-19 recovery, hospital discharge should not be seen as the end of COVID treatment. Long COVID is a syndrome that demands resources, and the presence of oral changes such as xerostomia when not properly treated, can increase the cost of follow-up [8].

Primary approaches in the initial treatment of xerostomia involve behavioral and adaptive measures for symptom control, prevention of complications, and reduction of hyposalivation. These include careful dental evaluation emphasizing proper oral hygiene, the use of lowsugar diets, daily topical fluoride, antimicrobial rinses for the prevention of dental caries, and oral hydration. Patients should be encouraged to make lifestyle changes, such as quitting smoking, reducing consumption of caffeinecontaining beverages, and preventing mouth breathing. They should also receive balanced nutritional guidance [3]. Additionally, strategies aimed at alleviating dry mucosa and dysphagia are recommended, such as the use of oral lubricants, artificial saliva, measures for aspiration prevention, and careful use of liquids during meals [9].

Concurrently, studies demonstrate that photobiomodulation therapy (PBM) is often used in the treatment of oral diseases and presents itself as a non-invasive, low-cost, safe therapy that benefits the quality of life of these patients. Photobiomodulation refers to a series of therapies in which non-ionizing light beams, including lasers, LEDs, and broadband light in the visible and infrared spectra, interact with biological tissues for different purposes. This includes electromagnetic radiation, unidirectional, monochromatic, narrow-beam, parallel propagation (collimation), and photon waves in phase (coherence) [10–13].

Numerous photobiomodulation techniques have been employed in the treatment of oral mucosal lesions, and clinical studies have investigated their efficacy specifically for the treatment of xerostomia from various etiologies [14–21], making this technique a therapeutic option for the treatment of xerostomia also arising from COVID-19.

Photobiomodulation can increase the number of ducts, epithelial cell mitosis, protein synthesis, glandular blood circulation, salivary flow rate, and tissue healing, while reducing inflammation [22]. These effects are crucial for its use in the treatment of salivary secretion disorders and xerostomia symptoms.

However, although the usefulness of PBM in the treatment of xerostomia and hyposalivation is established through intraoral or transcutaneous stimulation in the topography of salivary glands, studies applying PBM specifically to treat xerostomia or hyposalivation resulting from COVID-19 are lacking.

Based on these premises, this pioneering study aimed to investigate the clinical efficacy of a photobiomodulation protocol in the treatment of long COVID-19 xerostomia.

## 2. MATERIALS AND METHODS

## 2.1 Design

This is a single-center, randomized, controlled, double-blind pilot clinical trial involving 10 patients with long COVID-19 xerostomia recruited at the University hospital during the year 2023. This study complies with the CONSORT Statement for clinical trials [23] and adheres to research ethics guidelines in accordance with the Declaration of Helsinki. The research protocol for this study was registered prior to data collection on the Clinical Trials website (https://clinicaltrials.gov/) under registration number NCT05760092. The study did not interfere with the clinical monitoring and medical decisions of the healthcare team or the patient's medical routines.

#### 2.2 Participants

Ten adult patients with long COVID-19 after laboratory-confirmed acute SARS-CoV-2 infection, presenting xerostomia after SARS-CoV-2 acute infection and persisting for at least 2 months not explained by concurrent alternative diagnoses. Xerostomia was clinically assessed during the first in-person evaluation at the University, based on the study by Fantozzi et al. [24] and following the criteria published by Löfgren et al. [25] comprising xerostomia as the subjective sensation of oral dryness reported by the patient.

#### 2.3 Exclusion Criteria

- Patients with pre-existing conditions presenting xerostomia before SARS-CoV-2 infection.
- Patients without a defined diagnosis, even if they have symptoms and complaints consistent with long COVID-19.
- Previous use in the last 90 days of Laser or other PBM techniques for the same or other indications.
- Systemic inflammatory diseases (rheumatoid arthritis, Reiter's syndrome, ankylosing spondylitis, generalized polyarthritis, neoplasms) uncontrolled previous metabolic or endocrine disorders.
- Severe cognitive or psychiatric disorders requiring psychiatric care or impairing study understanding and psychosocial disorder preventing adherence to treatment.
- Steroid injections within the last 48 hours prior to the initial study assessment.
- Use of immunosuppressive corticosteroid at dose (20 mg daily of prednisone or equivalent for at least 14 days).
- Infection or tumor at the site of therapy application.
- Signs, symptoms, or laboratory changes suggestive of acute COVID-19 reinfection.
- Any photosensitive disease or lightsensitive condition.
- Pregnancy.

# 2.4 Randomization, Allocation, and Blinding

After obtaining informed consent from all patients, those included in the study were randomized and allocated to one of the two study groups. Patients were assigned to the two groups using randomization in the online

software Research Randomizer (https://www.randomizer.org/), which generates a random, sequential list for randomization. Participants were randomized into two groups: the intervention group [PBM therapy + standard treatment for xerostomia] and the control group [Placebo PBM therapy + standard treatment for xerostomia].

The participant was allocated to the corresponding group based on the randomization list, and only the evaluator responsible for the allocation and therapy application knew which group the patient belonged to. At the time of allocation, opaque envelopes were labeled with sequential numbers, each containing information about the corresponding experimental group according to the randomization list order. The envelopes were sealed and remained sequentially numbered until the treatment phase. Immediately prior to treatment, the researcher responsible for administering the treatment would open an envelope (without altering the numerical sequence) and proceed with the indicated procedure. Throughout the study, patients remained blinded. The researcher conducting evaluations was also blinded to group allocations, and the researcher administering the intervention was unaware of the assessment results, ensuring a double-blind study design.

#### 2.5 Interventions

# 2.5.1 Standard treatment for xerostomia (PBM group and Placebo Group)

Patients received guidance from the principal researcher (PI) on proper oral hygiene, low-sugar diets, daily topical fluoride use, and antimicrobial mouth rinses for dental caries prevention, as well as, oral hydration. They were advised to avoid smoking and consuming caffeinated beverages. When necessary, measures, such as oral lubricants, artificial saliva, aspiration prevention, and careful fluid intake during meals were instituted. All study participants were also referred to outpatient clinics at the University for medical follow-up to control medications, underlying conditions, and clinical status. They are also supported by a nutritional follow-up team and dental total care.

#### 2.5.2 PBM intervention group

In addition to the standard treatment described above, PBM therapy sessions were conducted twice a week for 6 consecutive weeks in one of the medical clinical offices at the University. Based on studies by Heiskanen and Hamblin [26], Golez et al. [27], Marashian et al. [28], Matos et al. [29], Sachet et al. [30], and Nemeth et al. [18], irradiation was performed transcutaneously on the cutaneous topography of the salivary glands using the Fluence Maxx HTM <sup>™</sup> device, covering an irradiation area of a LED cluster with 13.20 cm<sup>2</sup> (area of each LED 0.282cm<sup>2</sup>). The method involves applying a red LED cluster to the topography of the three major pairs of salivary glands (1 application in parotid and 1 concurrent application in submandibular and sublingual for each side) extraorally. The parameters used are detailed in Table 1. Participants in the control group received the standard xerostomia treatment described above as well as placebo PBM to mask the treatment. The number of points, frequency, and location of the PBM application were the same as those described in the PBM Intervention Group item, but the placebo PBM device was turned off. The noise when the device was activated was recorded and used to mimic the irradiation from a cell phone.

#### 2.6 Outcomes and Evaluations

The primary outcomes were improvements in the Oral Health Impact Profile (OHIP-14) [31] and the Xerostomia Inventory (XI) Scale [32].

Secondary outcomes were improvements on the Brazilian version of the SF-36 Quality of Life Scale [33], the Brazilian Version of Functional Independence Measure (FIM) [34], sialometry, and salivary pH.

A researcher blind to patient allocation carried out the pre-treatment assessment (on the same day as the application of the informed consent form and allocation into groups) and also the final assessment no later than 15 days after the last therapeutic session.

Epidemiological data were also collected from the medical records of the included patients: nutritional assessment and anthropometric measurements of body weight, height, and Body Mass Index (BMI) [35,36] age, gender, underlying clinical conditions, medications used, previous vaccination against COVID-19 status to characterize the sample.

#### 2.7 Statistical Analysis

Descriptive measures were obtained with the calculation of mean, standard deviation, median, and quartiles for groups and moments. To assess the normality of the data, the Shapiro-Wilk test was applied. For data with symmetrical (normal) distribution, Student's tmean comparison test was performed for groups fixing moments and a paired t-test for comparison between moments fixing groups. Data that did not present normality were represented as means and quartiles and the comparison for groups was made using the Mann-Whitney test fixing moments and the Wilcoxon test for moments fixing groups. In all tests, the significance level was set at 5% or the corresponding p-value. All analyses were performed using SAS for Windows, v.9.4, and STATISTICA for Windows, v.10.

Table 1. Description of the parameters used to perform PBM in parameters used to perform PBM in parametersxerostomia included in the study	atients diagnosed with

Parameters	Values/Units
Wavelength (λ)	660 nm
Radiant power (P) of the device	3000 mW
Irradiance	227 mW/cm <sup>2</sup>
Mode	Continuous
Technique	Perpendicular
Exposure time per point (t)	09 sec
Energy Density	2 J/cm <sup>2</sup>
Energy per session	54 J each side, 108 J total
Radiant energy (E) per LED	4.5 J
Energy per cluster	27 J
Area irradiated in each session	13.20 cm <sup>2</sup>
Extraoral locations	parotid glands
	submandibular glands
	Sublingual glands
Number of sessions and frequency	twice a week for 6 weeks
Application technique	perpendicular 01 cm distance between applicator and skin

#### 3. RESULTS

A total of 10 patients (05 PBM group and 05 control group) agreed to take part in the study and the diagnoses of long COVID and xerostomia after COVID were confirmed in the initial assessment. There was no withdrawal of participants during the study. No adverse events were reported. In 02 patients (PBM group), it was not possible to keep the blinding of the researcher during the intervention, even though these 02 participants remained blind in relation to the therapeutic group allocation. Also, in 02 patients (PBM group), it was also not possible to evaluate pre-treatment salivary pH. The clinical

and epidemiological data collected from the medical records of the included patients are presented in Table 2.

There were no statistically significant differences between the PBM and placebo groups in relation to the values of the FIM, SF-36, OHIP-14, XI, BMI, age, as well as sialometry or salivary pH evaluated in pre-intervention baseline moment, demonstrating homogeneity of the sample and groups. Also, it was no significant differences between the PBM and placebo groups in the post-intervention moments for all evaluated outcomes (Tables 3, 4, and 5; Figs. 1 and 2).

 Table 2. Clinical and epidemiological data collected from the medical records of included patients

Variables	Values
Age (years)	71.6 (mean)
Feminine	6 (60%)
Vaccinated*	3 (30%)
Type of service n (%)	
Outpatient	3 (30%)
Hospitalization	7 (70%)
Comorbidities n (%)	
Systemic Arterial Hypertension	7 (70%)
Dyslipidemia	5 (50%)
Diabetes Mellitus	4 (40%)
Chronic obstructive pulmonary disease	2 (20%)
Polypharmacy n (%)	4 (40%)
Nutritional status	
Low weight	2 (20%)
Eutrophy	6 (60%)
Overweight	0 (0%)
Obesity	2 (20%)

\*: 2 doses + 2 boosters

#### Table 3. Comparison of the age, polipharmacy and BMI in the groups at the baseline

Variables	Groups	Baseline mean (SD)	p value *
Age	Photobiomodulation	66.2±4.54	0.061
	Placebo	77±10.14	
BMI	Photobiomodulation	27.25±4.54	0.317
	Placebo	24.32±4.15	
Polypharmacy	Photobiomodulation	2.6±2,40	0.07
-	Placebo	3.0±1.87	

BMI Body Mass Index \*p-values refer to student's t-test

# Table 4. The mean and standard deviation values of salivary pH, levels of non- stimulated and stimulated saliva in PBM and placebo groups at baseline and post-treatment moment

Variables	Groups	Baseline mean (SD)	Post-treatment mean (SD)	p value**
Salivary pH	PBM	7.1±0.36	7.3±0.47	0.245
	Placebo	7.0±0.24	6.9±0.50	0.736
	p value*	0.652	0.190	-
Unstimulated	PBM	0.34±0.28	0.59±0.52	0.195
salivary flow	Placebo	0.61±0.23	0.61±0.30	0.986
-	p value*	0.136	0.931	-
Stimulated	PBM	0.74±0.22	1.29±0.47	0.091
salivary flow	Placebo	0.88±0.30	0.84±0.52	0.854
-	p value*	0.414	0.189	-
		*p-values refer to stude	nt's t-test	

\*\*p-values refer to student's t-test significant different for p-value < 0.05

# Table 5. The mean and standard deviation values of SF-36 Scale, OHIP-14, XI and FIM Scale in PBM and placebo groups at baseline and post-treatment moment

Variables Groups		Mean (SD)	Mean (SD)	p value**	
		Baseline (Q1 -Q3)	Post-treatment (Q1 -Q3)		
SF 36 (**)	PBM	89 (68-100)	97 (96-100)	0,617	
	Placebo	98 (52-99)	94 (54-99)	0,371	
	p valor	0,753	0,345	-	
OHIP-14 (**)	PBM	22 (14-28)	12 (5-13)	0,371	
	Placebo	16 (12-13)	22 (15-29)	0,371	
	p valor	1,000	0,530	-	
XI (**)	PBM	27 (18-38)	18 (15-20)	0,073	
	Placebo	25 (20-32)	28 (16-29)	0,371	
	p valor	0,834	0,463	-	
FIM (**)	PBM	90 (72-121)	102 (72-120)	0,671	
	Placebo	100(60-100)	108 (70-119)	0,073	
	p valor	0,529	1,00Ò	-	

p-values refer to paired t-test

significant different for p-value < 0.05

(\*\*) Mann-Whitney test testing groups and Wilcoxon test testing moments

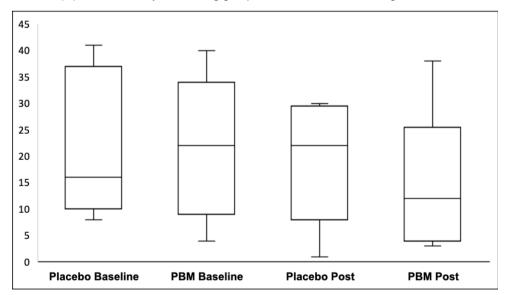

Fig. 1. Box-plot graph values found the OHIP-14 questionnaire, comparing the baseline and post intervention moments in the placebo and PBM groups

	Placebo mean (SD)			PBM mean (SD)		
	T1	T2	p value	T1	T2	p value
1-My mouth feel dry	2.2±1.30	1.8±1.48	0.662	2.4±1.67	2.8±1.09	0.668
2-I have difficulty in eating dry foods	2.0±0.70	2.2±1.09	0.741	2.8±0.83	1.0±0.70	0.006*
3-I get up at night to drink	2.4±1.51	1.8±1.58	0.544	2.0±0.70	0.6±0.54	0.008*
4-My mouth feels dry when eating a meal	2.2±0.83	1.8±1.30	0.582	2.0±1.22	1.4±1.14	0,445
5-I slip liquids to aid in swallowing food	2.6±1.14	1.6±1.34	0.240	2.2±1.48	0.4±0.54	0.050
6-I suck sweets or cough lollies to relieve dry mouth	1.6±1.34	2.6±1.14	0.240	2.4±0.84	1.2±1.30	0.133
7-I have difficulties swallowing certain foods	3.0±1.22	2.4±0.54	0.133	2.6±1.14	2.0±1.58	0.512
3-The skin of my face feels dry	1.8±2.04	1.4±1.67	0.744	1.8±1.48	1.6±1.14	0.817
9-My eyes feel dry	1.0±1.22	1.6±1.51	0.511	1.6±1.51	1.4±1.34	0.830
10-My lips feel dry	1.6±1.51	1.4±1.14	0.820	1.8±1.48	1.6±1.14	0.817
11-The inside of my nose feels dry	1.2±1.30	2.2±1.48	0.290	0,8±0.83	1,0±1,00	0.740

Table 6. Values found in XI scale comparing the baseline and post-intervention moments in the placebo and PBM groups for each item individually

SD standard deviation, (XI) Xerostomia Inventory, (T1) Baseline, (T2) Post-treatment moment. p-values refer to paired t-test. \*Significant different for p-value < 0.05

	Placebo mean (SD)			PBM mean (SD)		
	T1	T2	p value	T1	T2	p value
1 - Did you have trouble saying any words?	0.6±0.89	0.4±0.89	0.732	0.8±0.83	1.2±1.30	0.582
2 - Have you felt that the taste of food has gotten worse?	1.8±1.64	1.2±0.83	0.494	2.4±1.51	1.4±1.51	0.327
3 - Have you felt pain in your mouth or teeth?	1.2±1.09	1.2±0.83	1.000	1.6±1.67	1.2±0.83	0.649
4 - Did you feel uncomfortable eating any food?	2.2±1.64	1.4±0.89	0.374	2.8±1.64	2.2±1.30	0.541
5 - Were you worried?	0.8±0.83	0.8±0.83	1.000	0.6±0.89	0.6±1.34	1.000
6 - Did you feel nervous?	1.0±0.70	2.0±1.58	0.247	0.6±0.89	1.2±1.78	0.527
7 - Was your diet impaired?	2.2±1.30	2.6±1.14	0.619	3.2±1.09	1.4±1.14	0.034*
8 - Did you have to stop eating?	2.2±1.30	0.8±0.83	0.084	2.8±1.64	1.4±1.67	0.218
9 - Did you find it difficult to relax?	2.0±1.41	1.4±1.67	0.557	1.4±1.94	1.4±1.94	1.000
10 - Were you embarrassed?	1.4±0.54	2.0±1.41	0.415	1.0±1.73	0.4±0.89	0.517
11 - Were you annoyed with people?	1.0±0.70	0.8±0.83	0.694	0.2±0.44	0.2±0.44	1.000
12 - Did you have difficulty doing your daily tasks?	1.6±0.89	1.2±0.83	0.486	0.8±1.87	0.4±0.89	0.670
13 - Did you feel that your life got worse?	2.0±1.87	1.8±1.48	0.856	2.2±1.78	1.0±1.00	0.236
14 - You can't do your daily tasks	2.0±1.87	1.8±1.48	0.856	1.2±1.78	0.2±0.44	0.285

#### Table 7. Values found OHIP-14 questionnaire comparing the baseline and post-treatment moments in the placebo and PBM groups for each item individually

(SD) Standard Deviation, (OHIP-14) Oral Health Impact Profile-14, (T1) Baseline, (T2) Post-treatment moment

p-values refer to paired t-test \*Significant different for p-value < 0.05

Oliveira et al.; J. Adv. Med. Med. Res., vol. 36, no. 11, pp. 353-366, 2024; Article no.JAMMR.126540

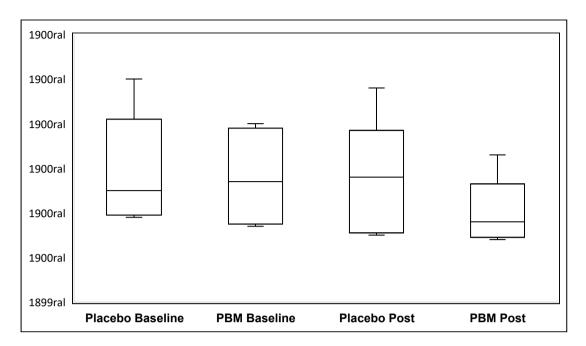

Fig. 2. Box-plot graph values found the XI scale, comparing the baseline and post-intervention moments in the placebo and PBM groups

In the individual analysis of the OHIP-14 items, it was found differences in the mean values of the PBM group for the question *"Was your diet impaired?"* (p 0.003) comparing the preintervention baseline moment with the postintervention PBM moment. In parallel, in relation to the XI items we found a difference in the mean values of the PBM group for the statement *"I get up at night to drink"*, (p 0.008) and for the statement *"I have difficulty in eating dry foods"*, (p 0.006), comparing the pre-intervention PBM moment in the PBM group not evident in the placebo group (Tables 6 and 7).

## 4. DISCUSSION

This pilot study evaluated a group of patients with long COVID-19-associated xerostomia who were treated using extraoral an photobiomodulation protocol targeting the of the salivary topography glands. The pioneering study used standardized scales to assess outcomes such as the sensation of xerostomia, oral functionality, quality of life, salivary pH, and sialometry in a long COVID population.

COVID-19 infection has local and systemic effects on multiple organs, including the mouth and tongue [37,38]. Although many studies have been published to evaluate the general impacts of these sequelae, oral manifestations are still

underestimated and not well understood [8,39]. Recently, a systematic review published by Gupta et al. [8] highlighted the high prevalence of oral manifestations among patients with COVID-19, particularly changes in taste (48%), followed by xerostomia (35%), oral ulceration (21%), hyperemia, and white lesions on the tongue and oral mucosa (2.4%). Interestingly, despite the high prevalence of xerostomia, concomitant salivary dysfunction was found in only 1.07% of cases, suggesting that the etiology of xerostomia in long COVID-19 is multifactorial.

Regarding the treatment of xerostomia, it is wellestablished that an interdisciplinary approach is primarily required. Although studies have already demonstrated that photobiomodulation is a promising technique for managing xerostomia of various etiologies, there are no studies evaluating its use specifically for xerostomia in long COVID. In this regard, this study is pioneering and has been designed by CONSORT guidelines.

In this study, we found a difference in the values of individual statements of the XI and OPHIP-14 scales when comparing baseline values with post-intervention values within the PBM group not observed in the placebo group. However, no significant differences were found between baseline and post-treatment values in the placebo group or the PBM group for any of the other outcomes evaluated. Additionally, there were no significant differences between the PBM and placebo groups in the post-intervention values for any evaluated outcomes. It is also important to highlight that, regarding the individual questions of the OHIP-14 and XI scales, the absolute values showed a tendency to improve during the treatment period for all groups. Specifically, the PBM group exhibited absolute values improvement in 9 statements of the OHIP-14 and 11 statements of the XI, while the placebo group showed improvement in 9 statements of the OHIP-14 and 10 statements of the XI. This suggests a tendency for improvement even in patients receiving a placebo, indicating that there may be some degree of spontaneous recovery in all cases.

Despite this, the total absolute values for stimulated salivary flow, FIM, OHIP-14 scales, and XI in the PBM group compared to the placebo group at the post-treatment moment are not statistically significant. The small sample size may have contributed to the lack of statistically significant differences in these values, despite the observed total numerical trend.

Regarding sample analysis, although there were no exclusion or inclusion criteria related to age, the mean age of the sample was over 60 years old, which reflects and may suggest that COVID xerostomia can be more likely in the elderly and frail population than in the young population, as well as other symptoms related to long COVID.

Finally, it is interesting to note that the values of stimulated salivary flow (averages of 0.74 ml/min in the PBM group and 0.88 ml/min in the placebo group) and non-stimulated salivarv flow (averages of 0.34 ml/min in the PBM group and 0.61 ml/min in the placebo group) preintervention were found to be within the normal [40,41], suggesting range that the pathophysiology of xerostomia in this population is not completely dependent on salivary volume and it may have influenced these negative results [7,42,43]. Other factors, such as inflammation of the taste buds, changes in the epithelium of the oral mucosa, or salivary biochemistry not studied in this project, may have a more determining role in xerostomia than the salivary volume itself. In fact, it has been highlighted for a long time the complexity of xerostomia and how factors such as quality of saliva, distribution of salivary flow, biochemical composition, fluid absorption, and evaporation, can impact xerostomia sensation [44-47].

In this context, intraoral PBM stimulation can be combined with extraoral methods to enhance symptom relief. Both intraoral and extraoral PBM of the salivary glands have distinct advantages and disadvantages. Intraoral irradiation offers precise targeting, less light dispersion, and easier access. However, it may cause discomfort or irritation to the mucosa during treatment, depending on the device and the patient's sensitivity. On the other hand, extraoral irradiation covers a broader area of the salivary glands, potentially leading to more effective stimulation of saliva production. It may also be less invasive and cause less discomfort compared to intraoral methods. However, extraoral irradiation might result in less precise targeting and greater scattering of therapeutic light. Therefore, the choice between these approaches should consider the individual needs and characteristics of each patient, as well as the desired outcome.

This pilot study has several limitations. The small sample size and short follow-up period may have negatively influenced the results, preventing the attainment of statistical significance for many of the evaluated outcomes. Additionally, while the scales used to assess oral functionality and quality of life are standardized and established, they remain subjective and prone to bias. Furthermore, the examiner was not blinded for two patients, and pH data was not collected for two cases, which affected the assessment of this outcome. It is also important to consider that factors not measured in this study, such as salivary biochemistry, other comorbidities that may influence or predispose patients to xerostomia, and mouth breathing, could have impacted the results. A more in-depth analysis, along with a thorough assessment of the clinical context, is essential for a comprehensive interpretation of these findings.

Despite these limitations, this study suggests that photobiomodulation may be a safe, and sideeffect-free technique for adjuvant treatment of long COVID xerostomia.

#### 5. CONCLUSION

This PBM protocol was not superior to placebo in treating long COVID xerostomia for the evaluated outcomes. However, it did show improvements in individual points of the OHIP-14 and XI scales, comparing pre-intervention values with postintervention values within the PBM group. Nonetheless, it is important to emphasize the need for additional studies with larger sample sizes and longer follow-up periods to confirm and expand upon these results. Additionally, it is crucial to identify factors associated with dry mouth, such as oral breathing, and to evaluate saliva biochemistry. Considering associated extra and intraoral PBM irradiation of the salivary glands could be studied as a future approach to improving saliva production in patients with xerostomia due to long COVID.

#### DISCLAIMER (ARTIFICIAL INTELLIGENCE)

Author(s) hereby declare that NO generative Al technologies such as Large Language Models (ChatGPT, COPILOT, etc.) and text-to-image generators have been used during the writing or editing of this manuscript.

#### CONSENT

As per international standards or university standards, patient(s) written consent has been collected and preserved by the author(s).

#### ETHICAL APPROVAL

This study meets the ethical guidelines for research and was approved by the Local University Research Ethics Committee under number 5.951.619 / Approval Number: CAAE 63694722.0.0000.5511 / 6.105.277. Participants were only included after obtaining proper consent and signing the Informed Consent Form (ICF). All patients received information regarding the study, its potential benefits and risks. All study procedures were explained in the ICF signed by all participants prior to inclusion. All published data or data made available do not contain sensitive or patient-identifying information.

## FUNDING

Programa de Excelência Acadêmica (PROEX) da Coordenação de Aperfeiçoamento de Pessoal de Nível Superior (CAPES)/ Brazil, granted through a Scholarship from the Post-Graduate Program at Universidade Nove de Julho, without any influence on the impartial conduct of the research to Ana Cristina F G Amorim (88887.818181/2023-00) and Talita Oliveira Lima (8887.864230/2023-00).

#### **SPONSOR**

Universidade Nove de Julho / UNINOVE provided consumables, internet access,

databases and bibliographic support, physical space and digital resources to carry out this study.

### **COMPETING INTERESTS**

Authors have declared that no competing interests exist.

#### REFERENCES

- Vistoso Monreal A, Polonsky G, Shiboski C, Sankar V, Villa A. Salivary gland dysfunction secondary to cancer treatment. Frontiers in Oral Health. 2022;3.
- 2. Ship JA, Hu K. Radiotherapy-induced salivary dysfunction. Semin Oncol. 2004;31 6 Suppl 18:29–36.
- 3. Kapourani A, Kontogiannopoulos KN, Manioudaki A-E, Poulopoulos AK, Tsalikis L, Assimopoulou AN, et al. A review on xerostomia and its various management strategies: The Role of Advanced Polymeric Materials in the Treatment Approaches. Polymers (Basel). 2022; 14:850.
- 4. Tanasiewicz M, HILDEBRANDT T, Obersztyn I. Xerostomia of various etiologies: A review of the literature. Advances in Clinical and Experimental Medicine. 2016;25:199–206.
- Centers for disease control and prevention CDC / EUA. Post-COVID Conditions: Overview for healthcare providers. 2023.
- Haunhorst S, Bloch W, Wagner H, Ellert C, Krüger K, Vilser DC, et al. Long COVID: A narrative review of the clinical aftermaths of COVID-19 with a focus on the putative pathophysiology and aspects of physical activity. Oxf Open Immunol. 2022;3.
- Jain A, Lamperti M, Lobo FA. Renin– Angiotensin–Aldosterone system imbalance and altered aquaporin activity: A new perspective for COVID-19-associated xerostomia. Ear Nose Throat J. 2023;102:NP574–5.
- Gupta A, Shrivastav K, Agrawal A, Purohit A, Chanchlani R. Estimating the prevalence of oral manifestations in COVID-19 patients: A systematic review. Osong Public Health Res Perspect. 2023;14:388–417.
- Riley P, Glenny A-M, Hua F, Worthington H V. Pharmacological interventions for preventing dry mouth and salivary gland dysfunction following radiotherapy. Cochrane Database Syst Rev. 2017; 7:CD012744.

- de Freitas LF, Hamblin MR. Proposed mechanisms of photobiomodulation or lowlevel light therapy. IEEE Journal of Selected Topics in Quantum Electronics. 2016;22:348–64.
- 11. Hamblin M, Huang Y. Handbook of Photomedicine. CRC Press; 2013.
- 12. Hamblin MR. Mechanisms and mitochondrial redox signaling in photobiomodulation. Photochem Photobiol. 2018;94:199–212.
- Zein R, Selting W, Hamblin MR. Review of light parameters and photobiomodulation efficacy: Dive into complexity. J Biomed Opt. 2018;23:1.
- de Pauli Paglioni M, Araújo ALD, Arboleda LPA, Palmier NR, Fonsêca JM, Gomes-Silva W, et al. Tumor safety and side effects of photobiomodulation therapy used for prevention and management of cancer treatment toxicities. A systematic review. Oral Oncol. 2019;93:21–8.
- 15. Kauark-Fontes E, Migliorati CA, Epstein JB, Treister NS, Alves CGB, Faria KM, et al. Extraoral photobiomodulation for prevention of oral and oropharyngeal mucositis in head and neck cancer patients: interim analysis of a randomized, double-blind, clinical trial. Supportive Care in Cancer. 2022;30:2225–36.
- Lopes C de O, Mas JRI, Zângaro RA. Prevenção da xerostomia e da mucosite oral induzidas por radioterapia com uso do laser de baixa potência. Radiol Bras. 2006;39:131–6.
- Louzeiro GC, Teixeira D da S, Cherubini K, de Figueiredo MAZ, Salum FG. Does laser photobiomodulation prevent hyposalivation in patients undergoing head and neck radiotherapy? A systematic review and meta-analysis of controlled trials. Crit Rev Oncol Hematol. 2020;156: 103115.
- Nemeth L, Groselj M, Golez A, Arhar A, Frangez I, Cankar K. The impact of photobiomodulation of major salivary glands on caries risk. Lasers Med Sci. 2020;35:193–203.
- Pavesi VCS, Martins MD, Coracin FL, Sousa AS, Pereira BJ, Prates RA, et al. Effects of photobiomodulation in salivary glands of chronic kidney disease patients on hemodialysis. Lasers Med Sci. 2021;36:1209–17.
- 20. Varellis MLZ, Gonçalves MLL, Pavesi VCS, Horliana ACRT, de Fátima Teixeira da Silva D, Motta LJ, et al. Evaluation of

photobiomodulation in salivary production of patients with xerostomy induced by antihypertensive drugs: Study protocol clinical trial (SPIRIT compliant). Medicine. 2020; 99:e19583.

- Sousa AS, Silva JF, Pavesi VCS, Carvalho NA, Ribeiro-Júnior O, Varellis MLZ, et al. Photobiomodulation and salivary glands: A systematic review. Lasers Med Sci. 2020; 35:777–88.
- 22. Dompe C, Moncrieff L, Matys J, Grzech-Leśniak K, Kocherova I, Bryja A, et al. Photobiomodulation—Underlying mechanism and clinical applications. J Clin Med. 2020;9:1724.
- Moher D, Hopewell S, Schulz KF, Montori V, Gøtzsche PC, Devereaux PJ, et al. CONSORT 2010 Explanation and Elaboration: Updated guidelines for reporting parallel group randomised trials. J Clin Epidemiol. 2010;63:e1-37.
- 24. Fantozzi PJ, Pampena E, Di Vanna D, Pellegrino E, Corbi D, Mammucari S, et al. Xerostomia, gustatory and olfactory dysfunctions in patients with COVID-19. Am J Otolaryngol. 2020;41:102721.
- 25. Löfgren CD, Wickström C, Sonesson M, Lagunas PT, Christersson C. A systematic review of methods to diagnose oral dryness and salivary gland function. BMC Oral Health. 2012;12:29.
- Heiskanen V, Hamblin MR. Correction: Photobiomodulation: Lasers vs. light emitting diodes? Photochemical & Photobiological Sciences. 2019;18:259– 259.
- Golež A, Frangež I, Cankar K, Frangež HB, Ovsenik M, Nemeth L. Effects of lowlevel light therapy on xerostomia related to hyposalivation: A systematic review and meta-analysis of clinical trials. Lasers Med Sci. 2021.

Available:https://doi.org/10.1007/s10103-021-03392-0

- 28. Marashian SM. Hashemian M. Pourabdollah M, Nasseri M, Mahmoudian S, Reinhart F, et al. Photobiomodulation improves serum cytokine response in mild to moderate COVID-19: The first randomized, double-blind, placebo controlled, pilot study. Front Immunol. 2022;13.
- 29. de Matos BTL, Buchaim DV, Pomini KT, Barbalho SM, Guiguer EL, Reis CHB, et al. Photobiomodulation therapy as a possible new approach in COVID-19: A systematic review. Life. 2021;11:580.

- Sachet P, Rocha BA, Lima FS, Pedrosa M da S, Guollo A, Melo Filho MR de, et al. Management of orofacial lesions with antimicrobial photodynamic therapy and photobiomodulation protocols in patients with COVID-19: A multicenter case series. Photodiagnosis Photodyn Ther. 2022; 38:102743.
- de Oliveira BH, Nadanovsky P. Psychometric properties of the Brazilian version of the Oral Health Impact Profile– short form. Community Dent Oral Epidemiol. 2005;33:307–14.
- Thomson WM, van der Putten G-J, de Baat C, Ikebe K, Matsuda K, Enoki K, et al. Shortening the Xerostomia Inventory. Oral Surgery, Oral Medicine, Oral Pathology, Oral Radiology, and Endodontology. 2011;112:322–7.
- Campolina AG, Bortoluzzo AB, Ferraz MB, Ciconelli RM. Validação da versão brasileira do questionário genérico de qualidade de vida short-form 6 dimensions (SF-6D Brasil). Cien Saude Colet. 2011;16:3103–10.
- Riberto M, Miyazaki MH, Jucá SSH, Sakamoto H, Pinto PPN, Battistella LR. Validation of the Brazilian version of functional independence measure. Acta Fisiátrica. 2004;11.
- 35. Lipschitz DA. Screening for nutritional status in the elderly. Prim Care. 1994;21:55–67.
- World Health Organization Report. Obesity: Preventing and managing the global epidemic. Report of a WHO consultation. World Health Organ Tech Rep Ser. 2000;894:i–xii, 1–253.
- Amorim dos Santos J, Normando AGC, Carvalho da Silva RL, Acevedo AC, De Luca Canto G, Sugaya N, et al. Oral Manifestations in Patients with COVID-19: A 6-Month Update. J Dent Res. 2021;100:1321–9.

- Amorim dos Santos J, Normando AGC, Carvalho da Silva RL, Acevedo AC, De Luca Canto G, Sugaya N, et al. Oral Manifestations in Patients with COVID-19: A Living Systematic Review. J Dent Res. 2021;100:141–54.
- Fisher J, Monette DL, Patel KR, Kelley BP, Kennedy M. COVID-19 associated parotitis. Am J Emerg Med. 2021;39:254.e1-254.e3.
- 40. Humphrey SP, Williamson RT. A review of saliva: Normal composition, flow, and function. J Prosthet Dent. 2001;85: 162–9.
- 41. Sreebny L. Saliva in health and disease: An appraisal and update. Int Dent J. 2000;50:140–61.
- 42. Saniasiaya J. Xerostomia and COVID-19: Unleashing Pandora's Box. Ear Nose Throat J. 2021;100 2\_suppl:139S-139S.
- 43. Sasso-Cerri E, Martinelli VD, de Oliveira SA, da Silva AAS, de Moraes JCG, Cerri PS. Submandibular Gland Pathogenesis Following SARS-CoV-2 Infection and Implications for Xerostomia. Int J Mol Sci. 2024;25:6820.
- 44. Oliveby A, Lagerlöf F, Ekstrand J, Dawes C. Studies on Fluoride Excretion in Human Whole Saliva and Its Relation to Flow Rate and Plasma Fluoride Levels. Caries Res. 1989;23:243–6.
- 45. Dawes C. How Much Saliva Is Enough for Avoidance of Xerostomia? Caries Res. 2004;38:236–40.
- Vinke J, Oude Elberink M, Stokman MA, Kroese FGM, Nazmi K, Bikker FJ, et al. Lubricating properties of chewing stimulated whole saliva from patients suffering from xerostomia. Clin Oral Investig. 2021;25:4459–69.
- 47. Song EC, Chung S, Kim JH. Molecular mechanisms of saliva secretion and hyposecretion. Eur J Oral Sci. 2024; 132.

**Disclaimer/Publisher's Note:** The statements, opinions and data contained in all publications are solely those of the individual author(s) and contributor(s) and not of the publisher and/or the editor(s). This publisher and/or the editor(s) disclaim responsibility for any injury to people or property resulting from any ideas, methods, instructions or products referred to in the content.

© Copyright (2024): Author(s). The licensee is the journal publisher. This is an Open Access article distributed under the terms of the Creative Commons Attribution License (http://creativecommons.org/licenses/by/4.0), which permits unrestricted use, distribution, and reproduction in any medium, provided the original work is properly cited.

Peer-review history: The peer review history for this paper can be accessed here: https://www.sdiarticle5.com/review-history/126540